Clinical case n° 1
Fig. 1-01 frontal view



Clinical case n° 1
Fig. 1-02 frontal while smiling



Clinical case n° 1
Fig. 1-03 frontal lips at rest



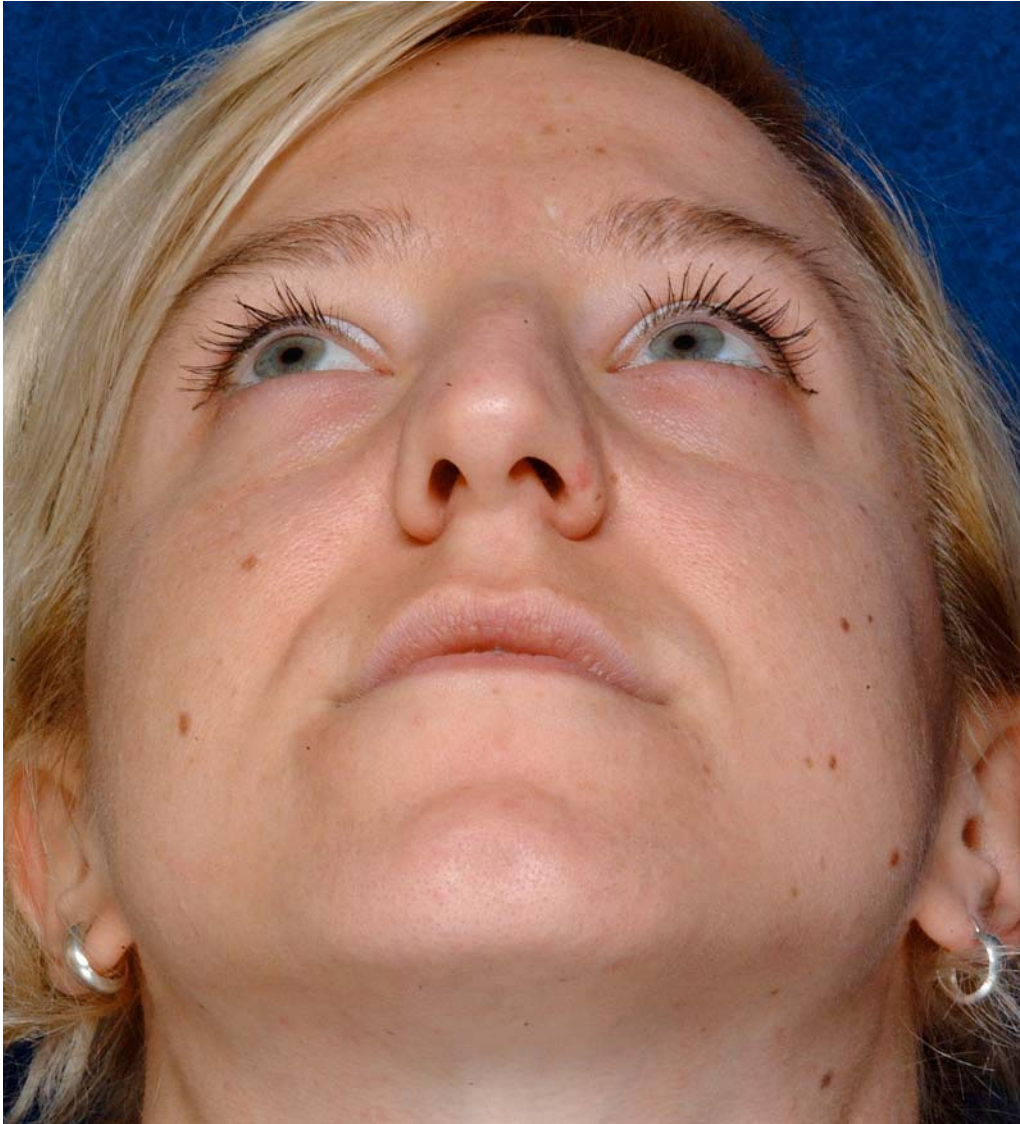

Clinical case n° 1
Fig. 1-04 basal view



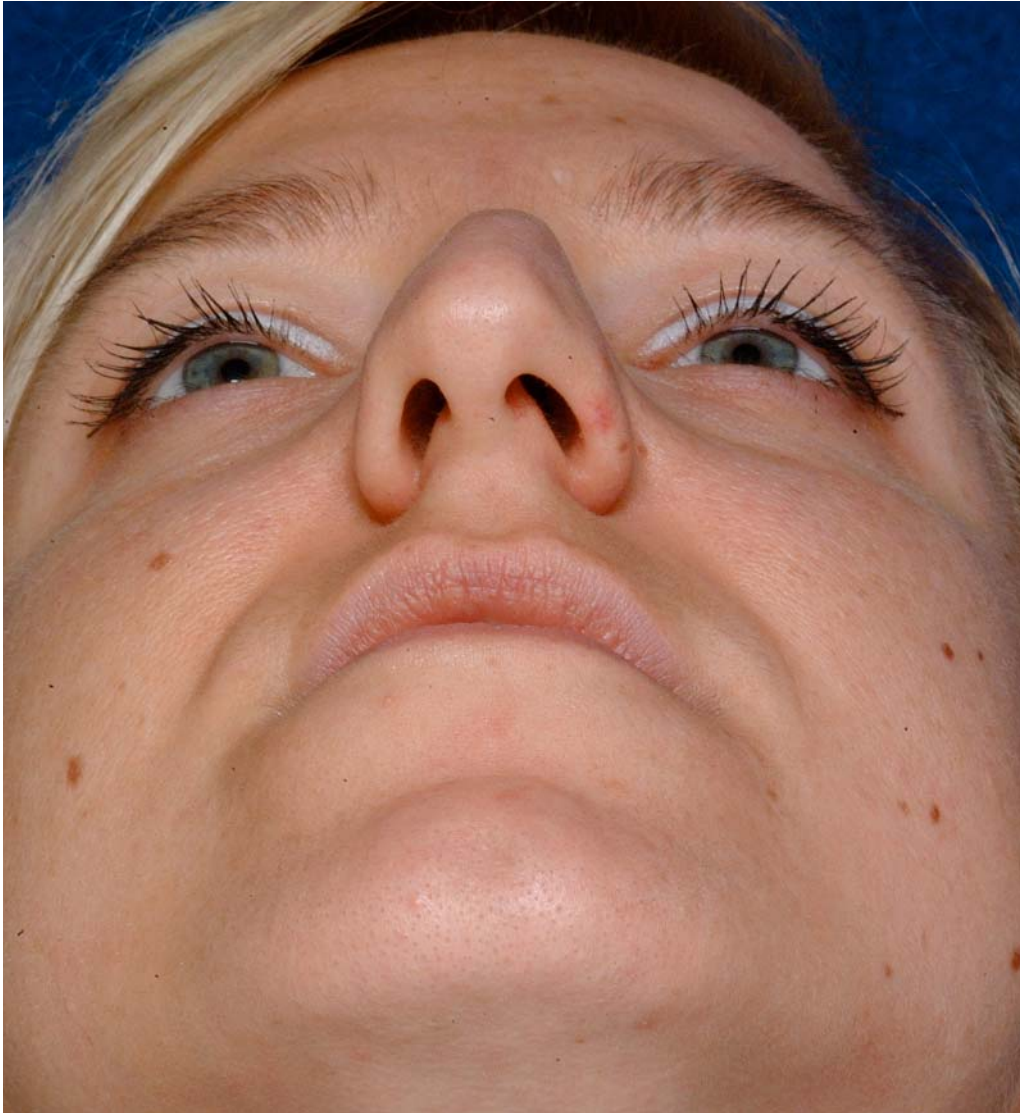

Clinical case n° 1
Fig. 1-05 basal view



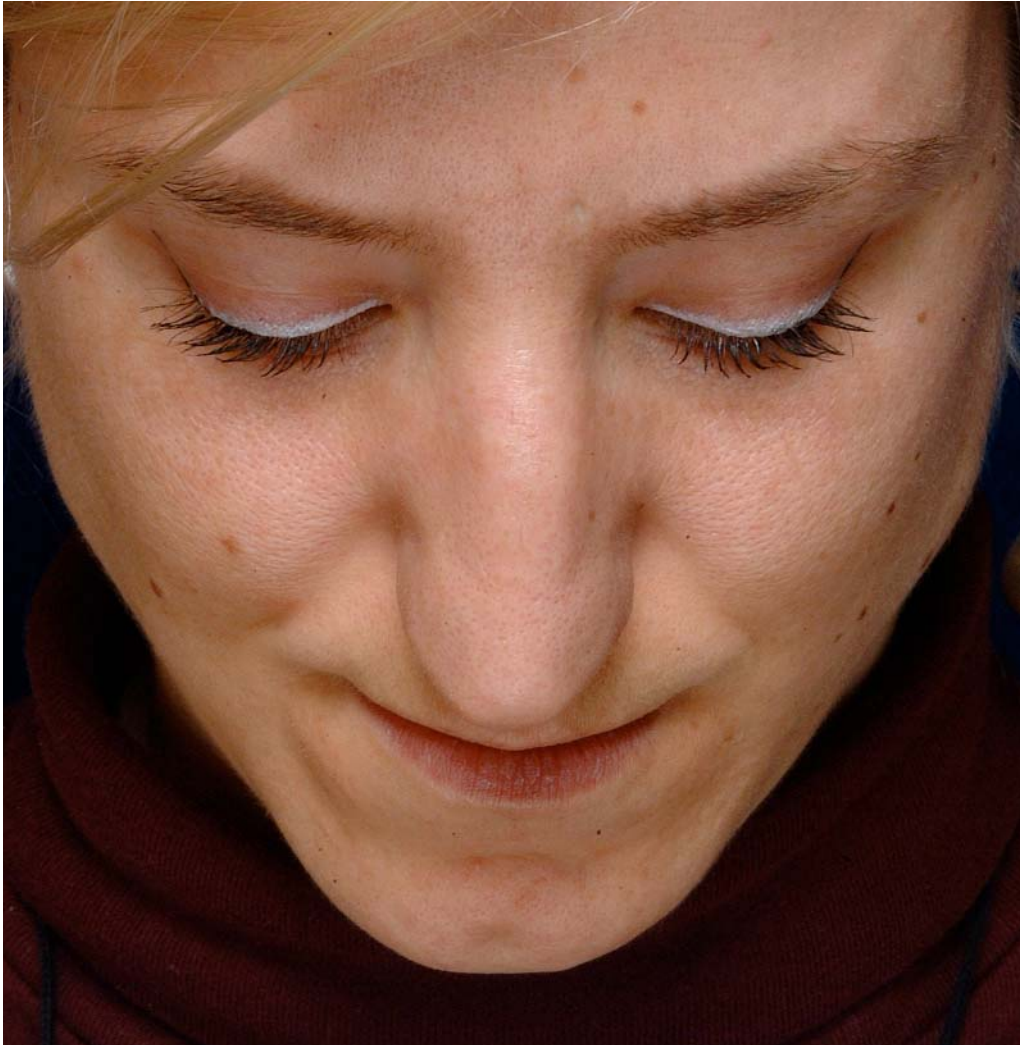

Clinical case n° 1
Fig. 1-06 face down view



Clinical case n° 1
Fig. 1-07 oblique right view



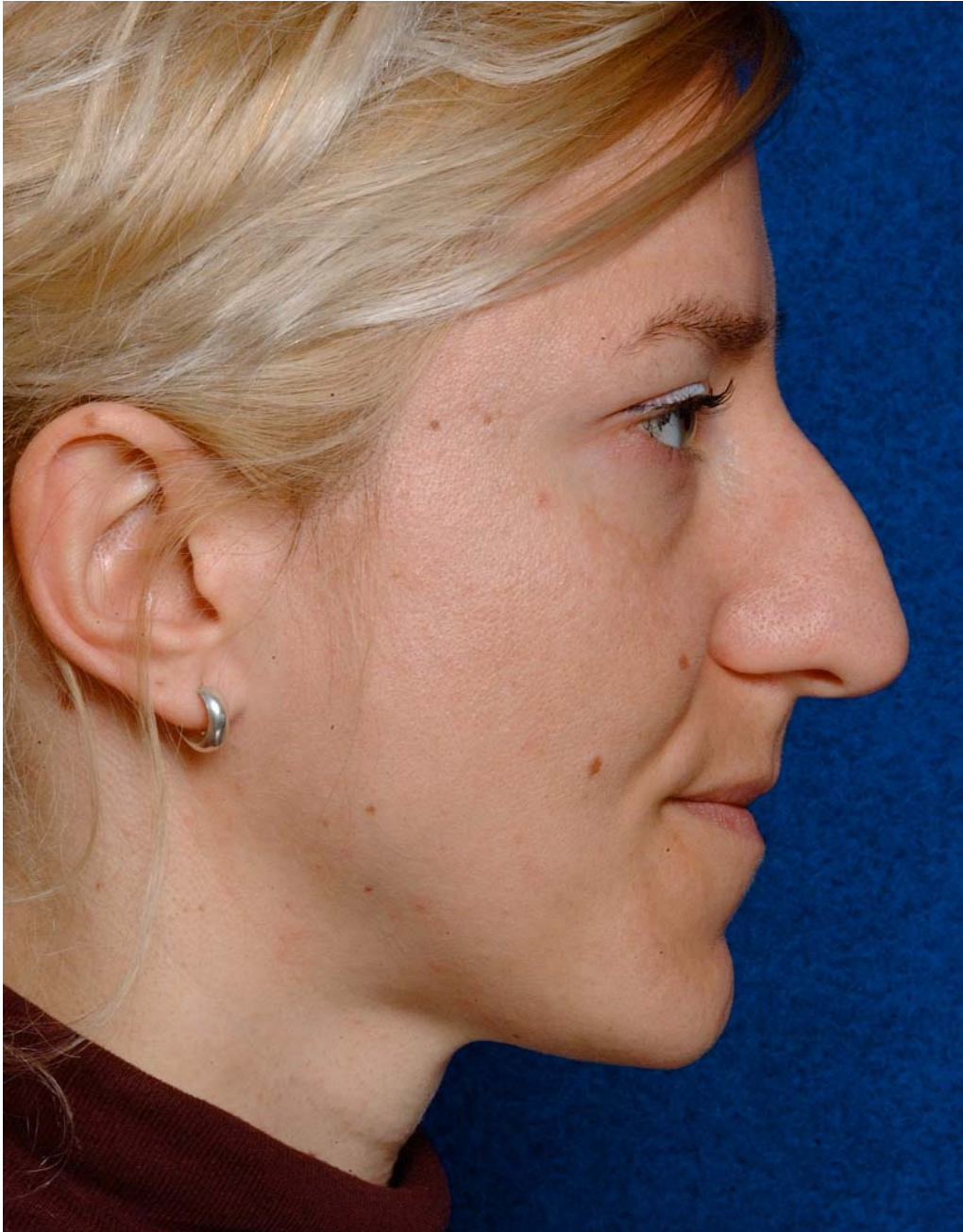

Clinical case n° 1
Fig. 1-08 profile right view



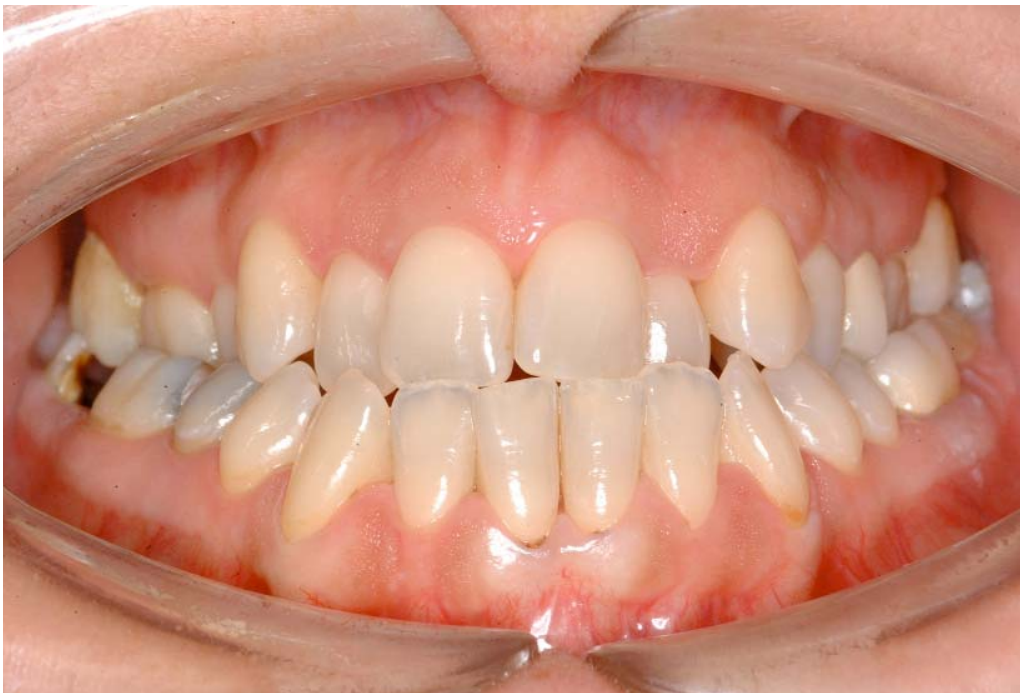

Clinical case n° 1
Fig. 1-09 intraoral view



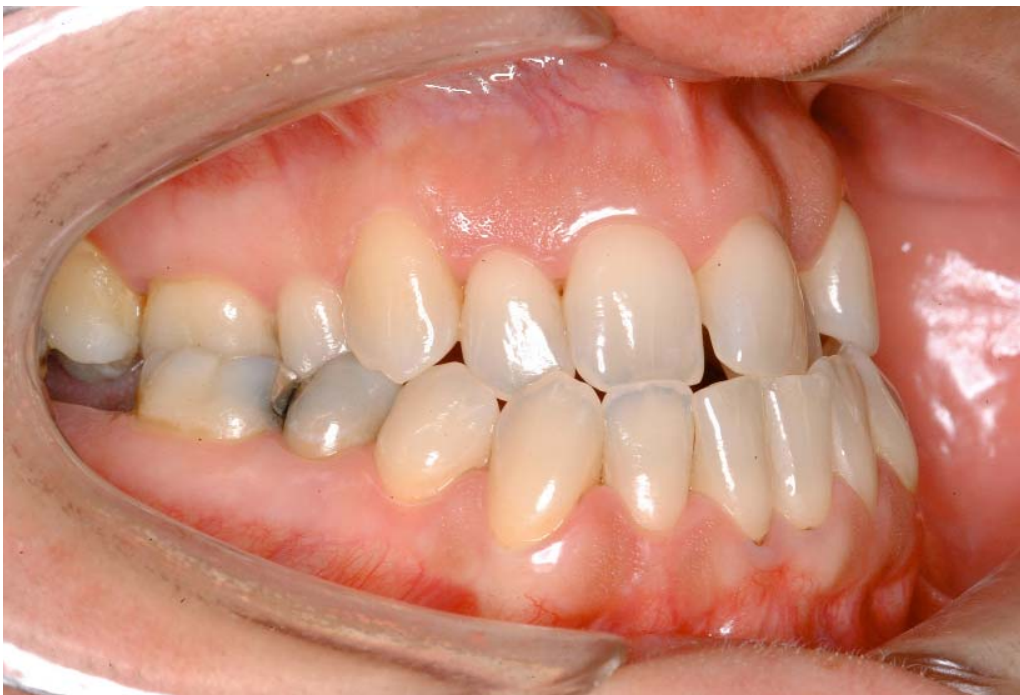

Clinical case n° 1
Fig. 1-10 intraoral view



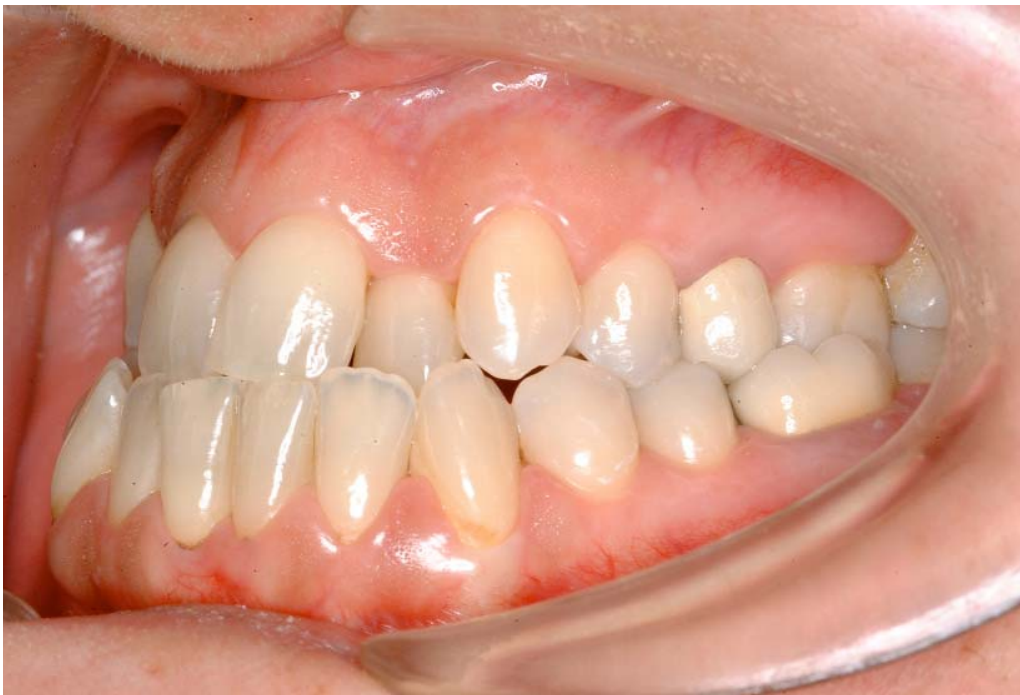

Clinical case n° 1
Fig. 1-11 intraoral